

Vene difficili?



KEEP
CALM

...prova anche con l'ecografo

Monica Paolella

Picc Team Arezzo

?????



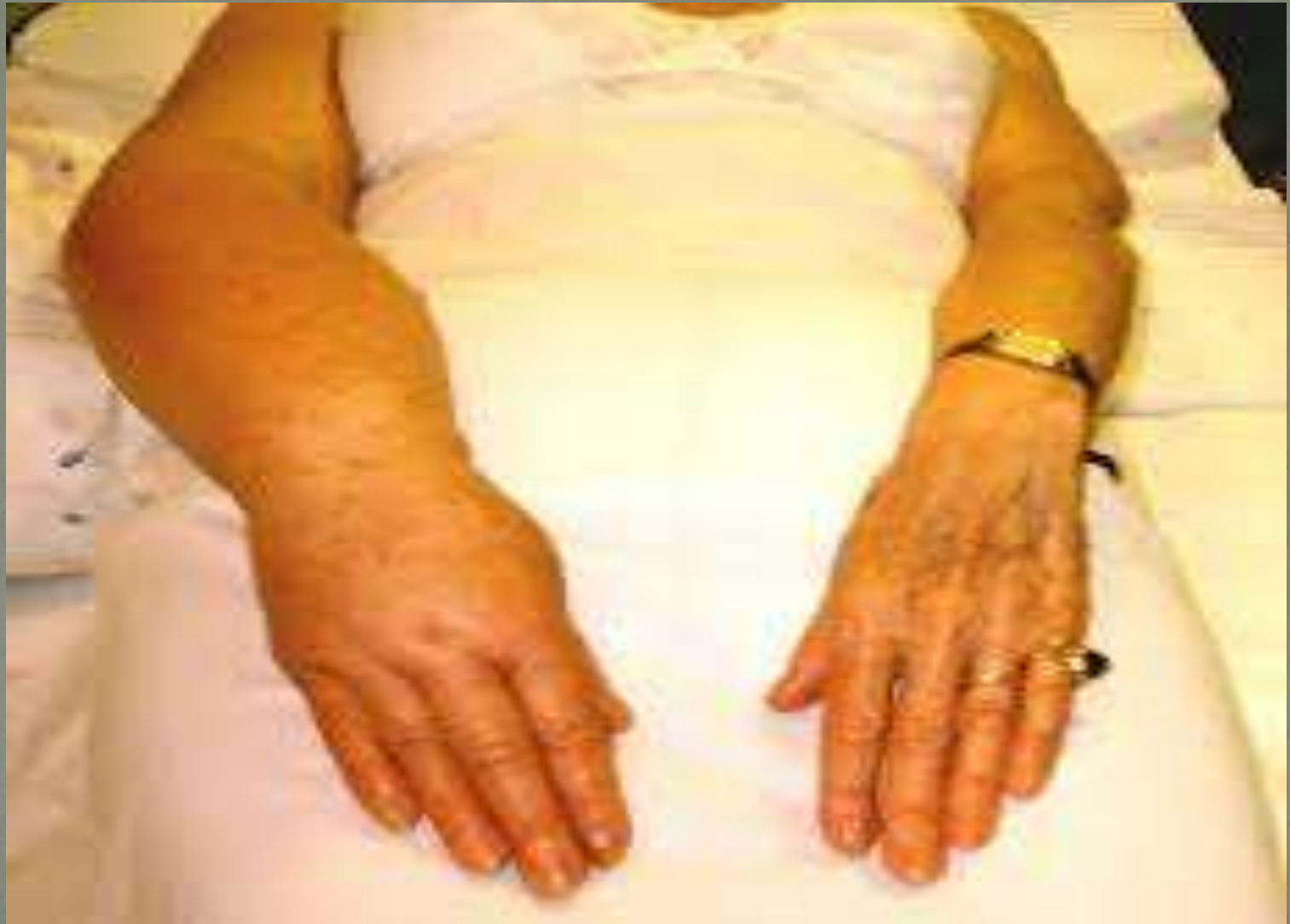

Anatomia generale



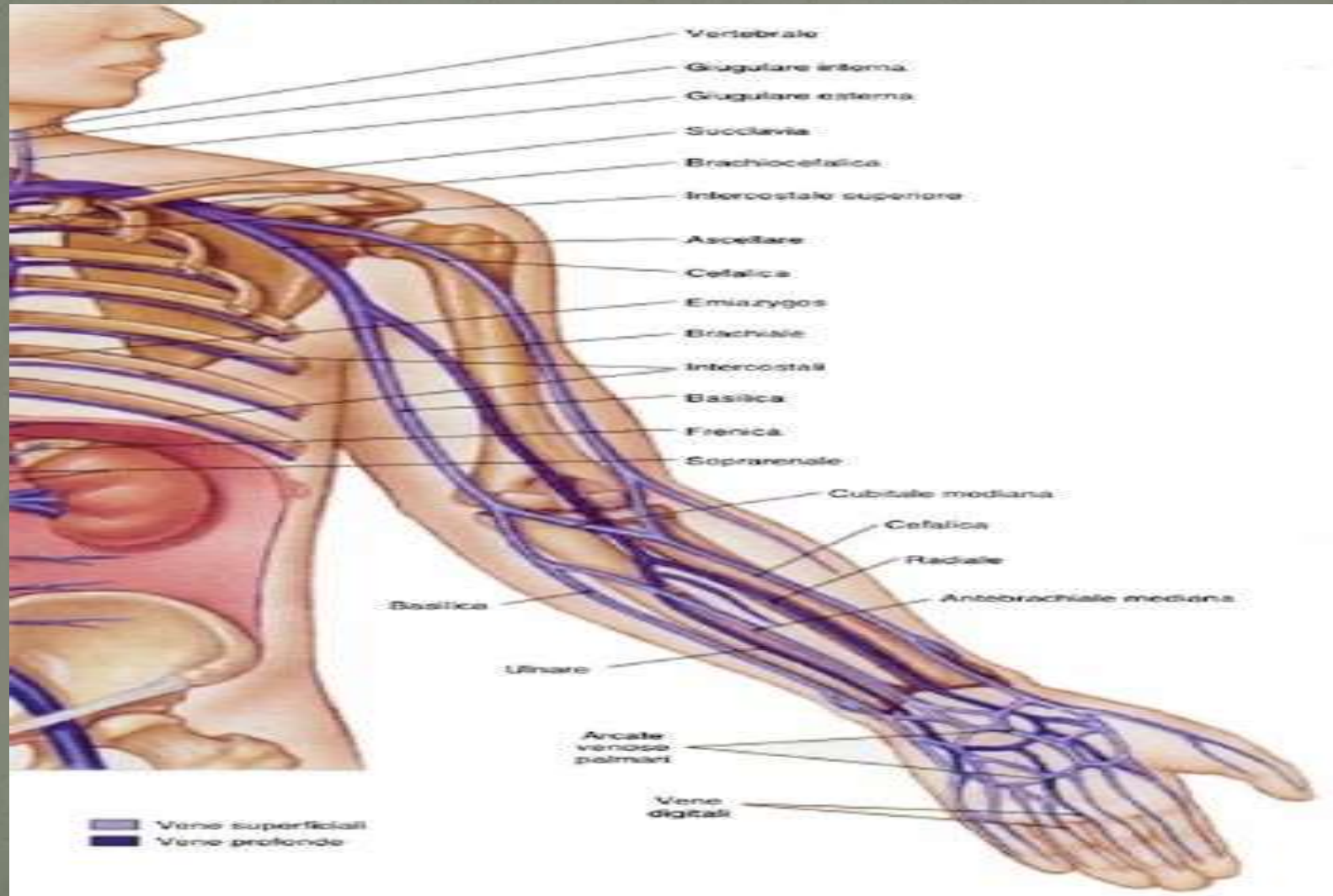

Vene profonde e superficiali



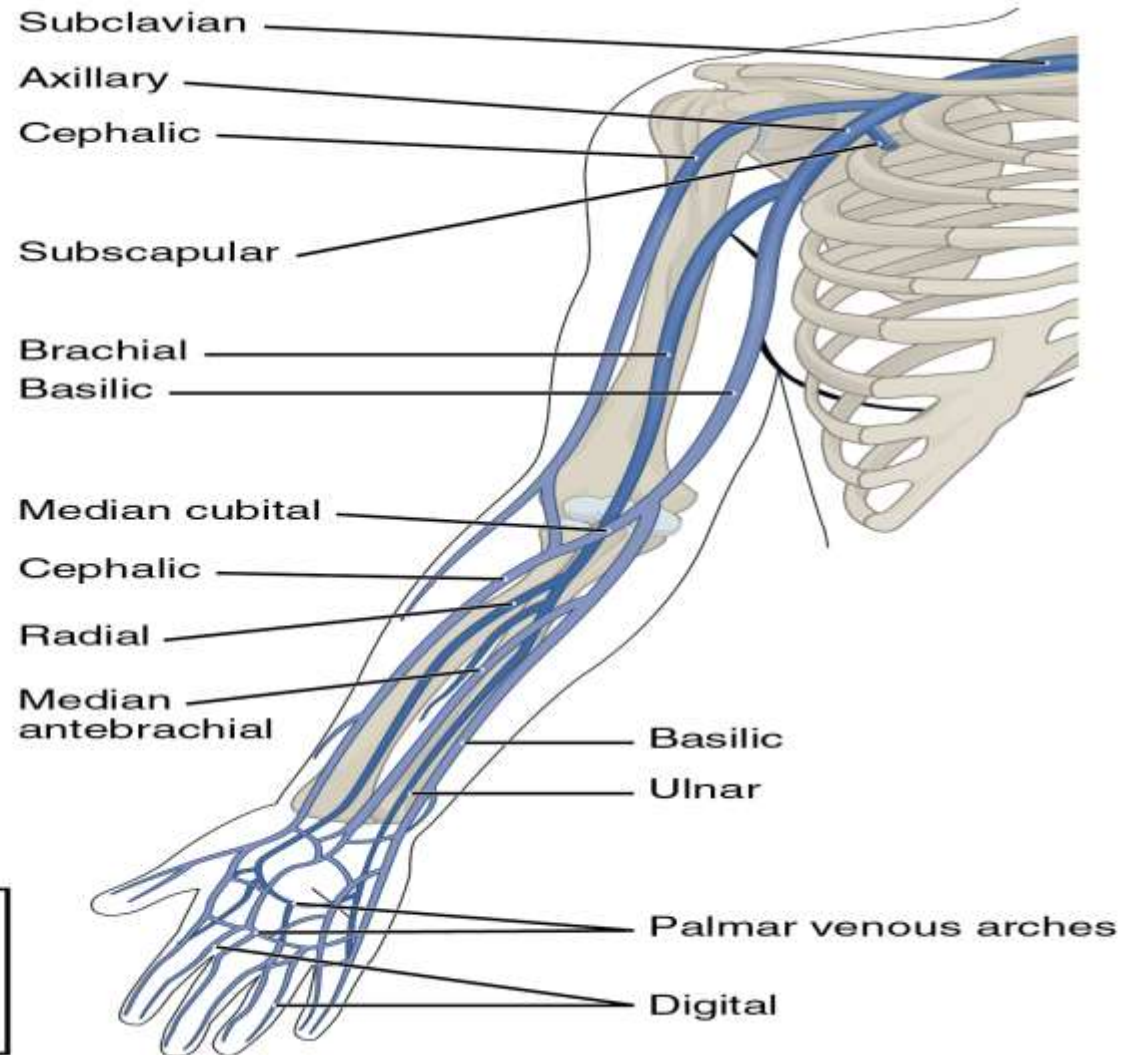

KEY



Deep veins

Superficial veins

Vene principali dorso mano e avambraccio



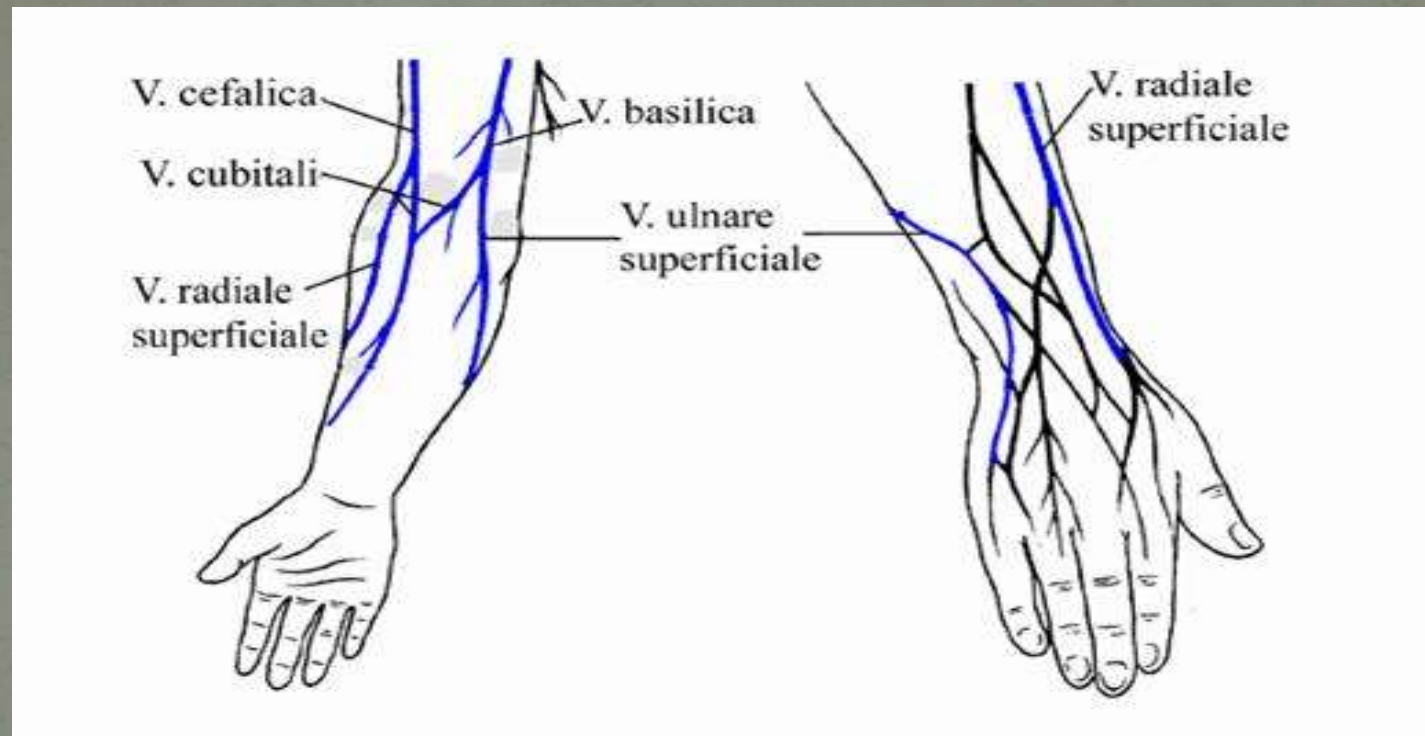

... non dimentichiamo ...

- [?] 1-nervo mediano
- [?] 2-nervo ulnare
- [?] 3-nervo cutaneo
- [?] 4-arteria brachiale



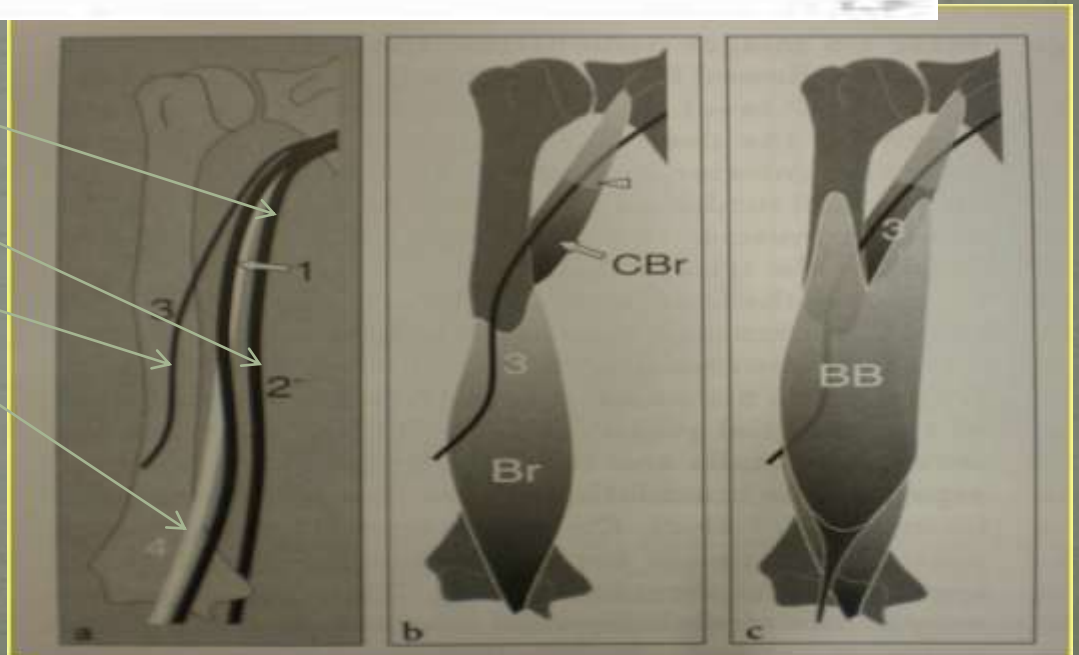

????? ... tutto chiaro

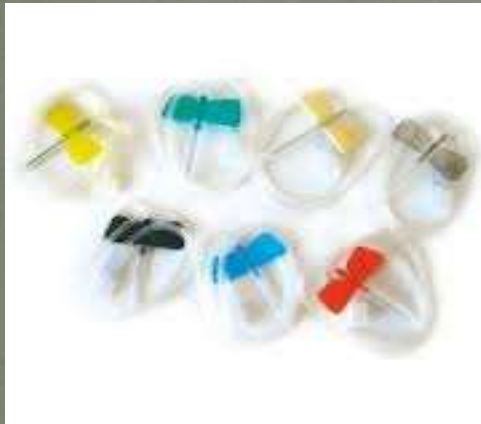

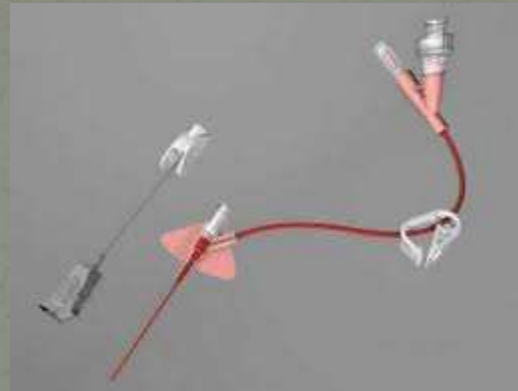

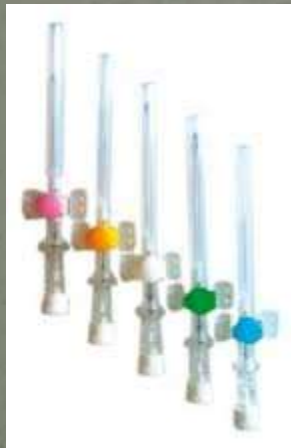

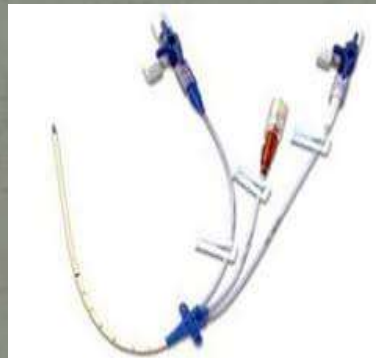

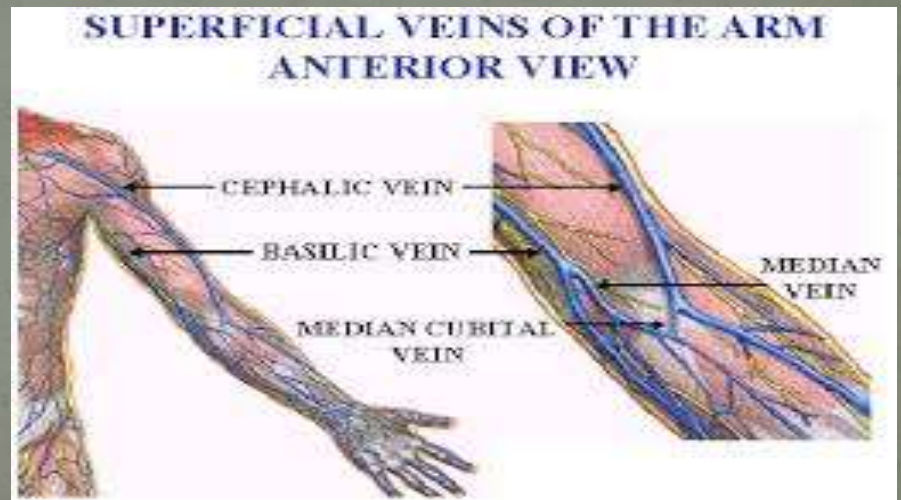

Aspetto Ecografico



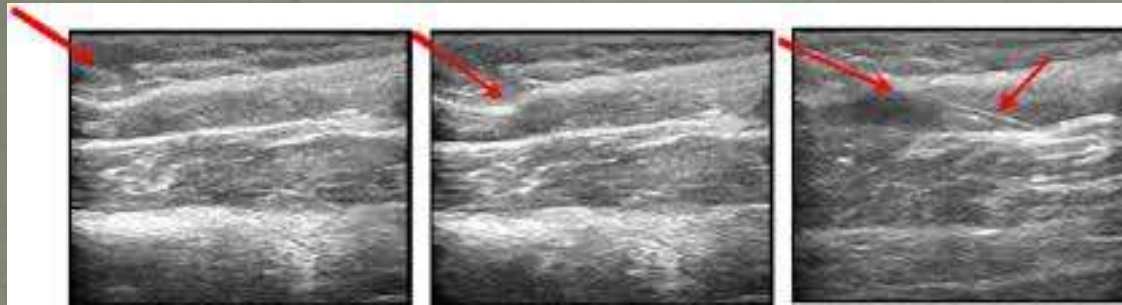

Orientamento sonda asse corto ago
out of plane



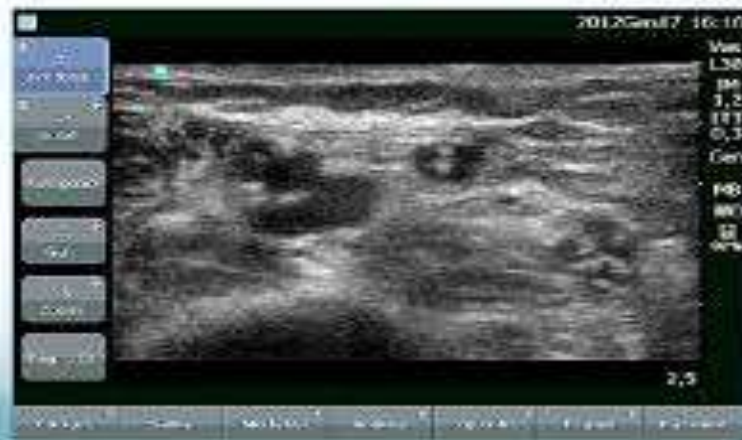

Sonda asse corto



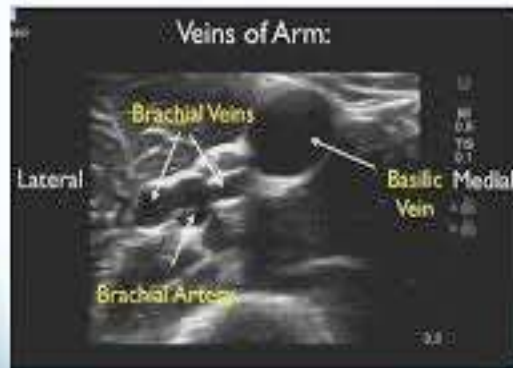

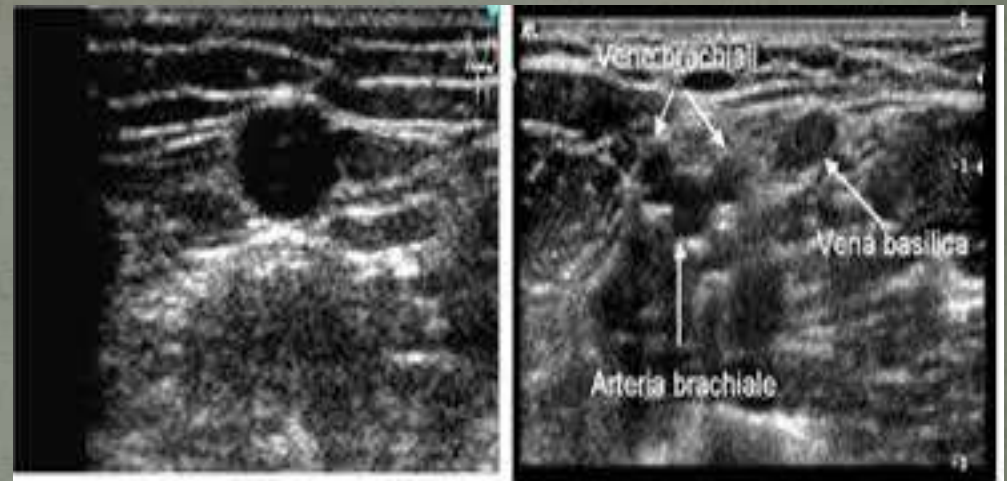

Grazie per l'attenzione

Grazie per l'attenzione